Relationship between bull signalment and testicular attributes in a Kenyan bull station

Peterkin Nzomo Munywoki¹, Ambrose Ng'eno Kipyegon¹, Wilkister Nakami Nabulindo¹, Roselyne Wambugu², and David Kios²

1. Department of Clinical Studies, Faculty of Veterinary Medicine, The University of Nairobi, Nairobi, Kenya; 2. Kenya Animal Genetic Resources Center, Nairobi, Kenya.

Corresponding author: Peterkin Nzomo Munywoki, e-mail: nzomomunywoki@gmail.com

Co-authors: ANK: kipyegon@uonbi.ac.ke, WNN: nabulindo@uonbi.ac.ke, RW: roselynewambugu83@gmail.com,

DK: kios.dk@gmail.com

Received: 29-02-2024, Accepted: 06-08-2024, Published online: 15-09-2024

doi: www.doi.org/10.14202/vetworld.2024.2072-2076 **How to cite this article:** Munywoki PN, Kipyegon AN, Nabulindo WN, Wambugu R, and Kios D (2024) Relationship between bull signalment and testicular attributes in a Kenyan bull station. *Veterinary World*, 17(9): 2072–2076.

Abstract

Background and Aim: Male fertility is essential to bovine reproduction, particularly when bulls are used for artificial insemination or single-sire breeding. Bull breeding and soundness examinations (BBSE) are routinely undertaken to identify potentially unfit bulls for breeding. Multiple criteria, including physical examination and determination of testicular and semen parameters, characterize BBSE. Knowledge interstices within this realm, especially in tropical African settings, necessitate pragmatic approaches to address the same. This study aimed to investigate the potential effects of bull parameters on testicular attributes in a tropical setting.

Materials and Methods: The present study recruited healthy bulls (n = 96) aged >16 months with active semen collection used for artificial insemination at the Kenya Animal Genetic Resources Center. The breed breakdown was as follows: Ayrshire (n = 40), Boran (n = 3), Friesian (n = 36), Guernsey (n = 5), Jersey (n = 7), and Sahiwal (n = 5). Age, breed, body weight, scrotal circumference (SC), and testicular echotexture were collected, and the findings were analyzed using R statistical software.

Results: SC increased with age and body weight (p < 0.0001). SC varied from one breed to the others (p < 0.0001). Furthermore, as determined using trans-scrotal ultrasonography, hyperechoic testicular lesions were present in 30.21% of the bulls imaged, and the incidence was significantly related to age (p < 0.001).

Conclusion: SC is significantly affected by age and body weight. The mean SC was higher in the *Bos indicus*, but this finding is only indicative because the Sahiwal and Boran sample sizes were small. Notably, the prevalence of hyperechoic testicular foci following trans-scrotal ultrasonography was common in older bulls. However, there is a need to further elucidate this phenomenon's pathophysiology with age as the etiology and possible sequelae of semen quality.

Keywords: age, body weight, breed, scrotal circumference, testicular ultrasonography.

Introduction

Male fertility is essential for bovine reproduction because individual bulls serve numerous cows [1]. Since the discovery and use of artificial insemination (AI) in the 1950s, bull breeding and soundness examination (BBSE) have been routinely undertaken to identify bulls that are potentially unfit for breeding [2]. Approximately 20%–40% of the bulls screened fail their BBSE and are deemed infertile. However, there are very few truly sterile bulls [3]. Multiple sire groups used for breeding may mask bulls with sub-fertility, but AI and single-sire groups emphasize the need to evaluate bull fertility [3]. No single criterion or parameter reliably

Copyright: Munywoki, *et al.* Open Access. This article is distributed under the terms of the Creative Commons Attribution 4.0 International License (http://creativecommons.org/licenses/by/4.0/), which permits unrestricted use, distribution, and reproduction in any medium, provided you give appropriate credit to the original author(s) and the source, provide a link to the Creative Commons license, and indicate if changes were made. The Creative Commons.org/ public Domain Dedication waiver (http://creativecommons.org/ publicdomain/zero/1.0/) applies to the data made available in this article, unless otherwise stated.

predicts bull fertility, thereby sanctioning the use of numerous criteria. The classification involves physical examination in which bulls must meet specific testicular development thresholds, sperm motility, and morphology. Although bulls should be free from venereal diseases and exhibit normal libido, they are not routinely evaluated during BBSE [3]. BBSE includes assessing body size and condition, muscling, scrotal circumference (SC), and freedom from physical defects and diseases [4].

Bulls with a large SC produce daughters and half-sib heifers with high fertility and early puberty [4]. Previous studies have revealed that semen quality is affected by numerous factors, including but not limited to age, season, SC, breed, and body weight [5–9]. SC is highly correlated with paired testicular weight, testosterone, and semen quality [4, 10, 11] and is expected to be >31 cm at 15 months of age [12]. Calves with an SC >23 cm on 200 days have a 95% chance of attaining an SC >34 cm at 12 months [13]. Other studies have reported that SC increases with body weight [9, 14, 15]. Trans-scrotal

Veterinary World, EISSN: 2231-0916

ultrasonography is a noninvasive tool for identifying testicular and epididymal lesions [16, 17]. Testicular fibrosis has been observed in bulls as early as 5–6 months with unclear pathology because spermatogenesis starts at 8–10 months [18]. However, literature comparing pixel intensity (PI) and its effect on semen quality is scarce [16]. Furthermore, studies that have compared the two variables have revealed an unclear impact of PI on semen quality [19] or no relationship [20].

This study compared bull signalment (age, body weight, and breed) with testicular attributes (SC and testicular echotexture) in bulls used for AI at the Kenya Animal Genetics Resource Center (KAGRC). The study area is in a tropical setting, where indigenous breeds remain largely understudied. Coupled with the breed diversity and the different adaptations of *Bos taurus* to different ecological zones, a study was necessary. Furthermore, to the best of our knowledge, the present study is the first in Kenya, thus providing invaluable insight into sub-Saharan Africa's livestock fertility and bull selection criteria.

Materials and Methods

Ethical approval

Ethical approval was obtained from the BACU Faculty of Veterinary Medicine (REF: FVM BAUEC/2023/418).

Study period and location

The study was conducted from January 2022 to March 2022 at The Kenya Animal Genetic Resource Center at -1.24238767621 (Latitude), 36.7338180542 (Longitude) Lower Kabete, Nairobi, Kenya, at 1777.36 m above sea level. The study recruited bulls of different breeds (n = 96), and the breed breakdown was as follows: Ayrshire (n = 40), Boran (n = 3), Friesian (n = 36), Guernsey (n = 5), Jersey (n = 7), and Sahiwal (n = 5). The bulls met the inclusion criteria (above 16 months, healthy, and in active semen collection).

Determination of bull signalment and testicular attributes

The study was cross-sectional in nature; individual bull records were used to determine breed and date of birth. Body weight was determined using a livestock weighing scale (AEA LTD, Nairobi, Kenya). The bulls were then restrained in a crush, and SC was measured using scrotal tape (Lane Manufacturing Co., Denver, CO, USA) as described by Foote [21].

A portable ultrasound machine (Minitüb GmbH, Hauptstraße 41, 84184 Tiefenbach, Germany) was used for trans-scrotal ultrasonography to determine the testicular echotexture. The testes were pushed ventrally and retained, and a coupling gel was uniformly applied to the footprint. B-mode ultrasonography using a linear probe at a frequency of 6.5 MHz was performed to image the testes, and both the cranial and caudal surfaces of the testes were imaged using a sagittal view. The testicular ultrasonograms were collectively analyzed and interpreted subjectively, and the findings were deemed normal or abnormal depending on the presence of hyperechoic testicular lesions.

Statistical analysis

Data were recorded and exported to Microsoft Excel 2016 (Microsoft Corporation; Redmond, WA) and R statistical software v. 2023.06.0+421 [22] for analysis. Simple linear regression models were used to determine the effect of age and body weight (predictors) on SC (criterion). The normality of the data was determined using a Shapiro-Wilk test, and parametric tests were indicated for data with a normal distribution. Fisher's one-way analysis of variance (ANOVA) determined SC variance in one breed from the next.

Logistic regression analysis was used to determine the relationship between age and the prevalence of hyperechoic testicular lesions. Differences were considered statistically significant when p < 0.05. Fisher's one-way ANOVA followed a Shapiro-Wilk normality test (p > 0.05) and Levene's test.

Results

Relationship between age and SC

The bulls were classified into five different age groups, and their respective SC means are presented in Table-1. A linear regression analysis showed that age significantly affected SC (p < 0.0001). Bulls below 3 years of age had the lowest SC (34.41 cm), whereas the SC was highest in bulls above 9 years (40.33 cm). A scatterplot in Figure-1 illustrates this finding.

Relationship between body weight and SC

A linear regression analysis revealed a significant relationship between body weight and SC (p < 0.0001). The SC was lowest in bulls weighing 400 kg and highest in bulls weighing >800 kg (Figure-2).

Effect of breed on SC

SC varied significantly from one breed to the next, as indicated by the p < 0.0001, F statistic (5.80), and an ES value 0.20 (>0.14) at 95% confidence level (CI) [0.06, 1.00]. The Bayes factor indicated that breed had a powerful effect on SC (-4.29), and the R² value (0.18) at 95% CI [0.04, 0.32] indicated that the model moderately favored the data. SC was highest in the *Bos indicus* and lowest in the *B. taurus* (Figure-3).

Effect of age on testicular echotexture

Testicular ultrasound examination revealed that 30.21% (n = 29) had hyperechoic testicular microfoci,

Table-1: Bull mean SC across different age groups.

Age group (years)	Number of bulls (n)	SC Mean
≤3	18	34.41 ± 1.994961
>3-5	20	37.39 ± 2.541503
>5-7	18	37.29 ± 2.266501
>7-9	21	40.33 ± 2.450578
>9	19	41.53 ± 3.061781
SC-Scrotal circ	umforonco	

SC=Scrotal circumference

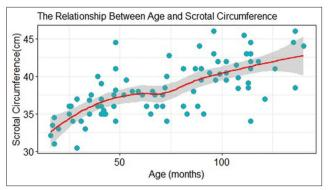

Figure-1: Scatter plot with a geom line showing the positive effect of age on scrotal circumference.

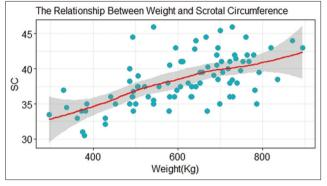

Figure-2: Scatter plot with a geom line showing the positive effect of weight on scrotal circumference.

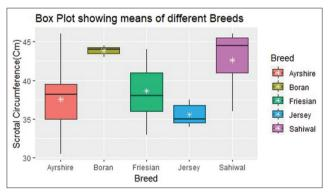

Figure-3: Box plot showing the 5-number summary and mean scrotal circumference of different breeds.

whereas 69.79% (n = 67) had normal findings. The results in Figure-4a were considered normal, whereas those in Figure-4b were considered abnormal after the observation of hyperechoic microfoci. Logistic regression revealed that age was significantly related to this phenomenon (p < 0.001). All 36-month-old bulls had normal testicular ultrasound findings. Hyperechoic testicular lesions were first noticed at 48 months, and the prevalence was highest in bulls above 84 months (62.06%).

The white arrows in Figures-4a and b show the mediastinum testis, whereas the blue arrows in Figure 4b show hyperechoic microfoci, which are indicative but not confirmatory of age-related fibrosis. The scrotal walls appear ventrally and dorsally. The testicular parenchyma is hypoechoic.

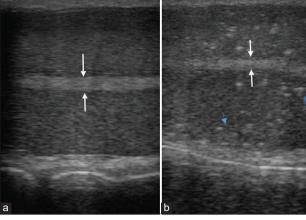

Figure-4: (a) Normal testes with relatively homogenous parenchyma and stippled medium echogenicity. The parenchyma surrounds a centrally located and more hyperechoic mediastinum testis (white arrows). (b) Small scattered hyperechoic microfoci (blue arrows) are randomly distributed in the parenchyma, which is characteristic of hyperechoic testicular lesions.

Discussion

SC is an essential parameter in breeding and soundness examination. A large SC is desirable because it is correlated with good semen quality [4, 11]. Bulls aged >12 months should have an SC of >31 cm [23]. In the present study, the youngest bull (16 months) had an SC of 32 cm, and the oldest bull (140 months) had an SC of 44 cm.

Bulls aged below 36 months had the lowest SC (34.41 cm) and the largest SC was recorded in bulls aged >108 months (41.53 cm) (p < 0.0001). These findings are consistent with those of previous reports by Brinks [24], Perumal [25], and Brito *et al.* [26]. The present study showed that SC increased exponentially up to 60 months. Beyond 60 months, SC increases but at a relatively slower rate, even in bulls aged >100 months, contrary to a previous study by Ahmad *et al.* [27], who reported that SC growth plateaus beyond 100 months.

Body weight affects SC, with heavy bulls exhibiting a large SC [9]. The present study reported a significant relationship between SC and bull weight (p < 0.0001), and these findings are consistent with those of previous studies by Menegassi *et al.* [9], Waite *et al.* [14], and Indriastuti *et al.* [15]. SC varies significantly between breeds in *B. indicus* and *B. taurus* (p < 0.0001) across all ages. Unlike Brito *et al.* [26], who found no significant effects of breed on SC in *B. indicus*, *B. taurus*, and crossbreeds, the present study reports significant variation among *B. indicus* and *B. taurus*, where *B. indicus* had a larger SC. Individual significant variations in SC were also reported among *B. taurus*.

Boran had the largest SC (43.83 cm), while Jersey had the lowest SC (35.57 cm). The Sahiwal had the second-largest SC (42.60 cm), higher than a similar study by Ahmad and Asmat [28], who used Sahiwal of similar age (>5 years) and reported a mean SC of 32.38 cm. The comparison between the *B. indicus* and the *B. taurus* is not conclusive but indicative due to the small *B. indicus* sample size (n = 8). Literature comparing SC across different breeds, however, remains scarce.

Ultrasound findings revealed hyperechoic testicular microfoci in 30.21% (n = 29) of the bulls. The sagittal view revealed excellent exposure of the mediastinum testes, dorsal and ventral scrotal borders, and testicular parenchyma on both caudal and cranial views. The onset of the observed testicular lesions was primarily influenced by age, as revealed by a logistic model (p < 0.001). A similar study reported that testicular fibrosis with an unclear etiology occurs as early as 5–6 months, even before spermatogenesis [18].

Degenerative testicular changes have а multifactorial etiology, including disease, trauma, environmental factors, and age-related idiopathic changes [29]. Tissue cysts from bulls chronically infected with Besnoitia besnoiti have been identified in the scrotal skin pampiniform plexus and testicular parenchyma [30]. Bulls with severe besnoitiosis develop early sterility with marked inflammatory response and vascular injury [31]. However, in the present study, abnormal testicular echotexture was not reported until 48 months. Most cases (62.06%) were recorded in bulls aged >84 months, indicating age as a potential precipitant of hyperechoic testicular lesions.

Conclusion

SC increases with age and body weight and significantly varies from breed to breed. *B. indicus* (Sahiwal and Boran) has a larger SC than *B. taurus* (Ayrshire, Friesian, Guernsey, and Jersey). This finding is, however, indeterminate but indicative given the small *B. indicus* sample size, and future studies can build on it by including a larger sample size. Finally, there is an increasing trend in the prevalence of hyperechoic testicular microfoci with increasing age. However, further research is needed to understand the effects of this phenomenon on semen quality.

Authors' Contributions

PNM, ANK, and WNN: Conceptualized and designed the study. PNM: Prepared and revised the manuscript. ANK and WNM: Supervised data collection and manuscript preparation and editing. RW and DK: Facilitated data collection at KAGRC. All authors have read, reviewed, and approved the final manuscript.

Acknowledgments

The authors thank the KAGRC and International Livestock Research Institute, Nairobi, Kenya, for providing the necessary facilities for the study. The authors did not receive any funding for this study.

Competing Interests

The authors declare that they have no competing interests.

Publisher's Note

Veterinary World remains neutral with regard to jurisdictional claims in published institutional affiliation.

References

- Hoflack, G., Van Soom, A., Maes, D., De Kruif, A., Opsomer, G. and Duchateau, L. (2006) Breeding soundness and libido examination of Belgian blue and Holstein Friesian artificial insemination bulls in Belgium and the Netherlands. *Theriogenology*, 66(2): 207–216.
- 2. Parkinson, T.J. (2004) Evaluation of fertility and infertility in natural service bulls. *Vet. J.*, 168(3): 215–229.
- 3. Kastelic, J.P. and Thundathil, J.C. (2008) Breeding soundness evaluation and semen analysis for predicting bull fertility. *Reprod. Domest. Anim.*, 43(suppl 2): 368–373.
- Barth, A.D. (2007) Evaluation of potential breeding soundness of the bull. In: Current Therapy in Large Animal Theriogenology. Elsevier, Netherlands; 2007, p228–240.
- Gopinathan, A., Sivaselvam, S.N., Karthickeyan, S.M. and Kulasekar, K. (2018) Effect of body weight and scrotal circumference on semen production traits in crossbred Holstein Friesian bulls. *Indian J. Anim. Reprod.*, 39(1): 24–27.
- Suyadi, S., Herwijanti, E., Septian, W.A., Furqon, A., Nugroho, C.D., Putri, R.F. and Novianti, I. (2020) Some factors affecting the semen production continuity of elite bulls: reviewing data at Singosari National artificial insemination center (SNAIC), Indonesia. *IOP Conf. Ser. Earth Environ. Sci.*, 478: 12080.
- Prastowo, S., Widyas, N., Ratriyanto, A., Kusuma, M.S.T., Dharmawan, P., Setiawan, I.A. and Bachtiar, A. (2019) Individual variance component of fresh semen quality in Bali Cattle (*Bos javanicus*) Bull. *IOP Conf. Ser. Earth Environ. Sci.*, 372(1): 12025.
- Sukirman, I., Sukmawati, E., Rasad, S.D. and Solihati, N. (2019) The influence of breed and type of extender on the quality of bull semen. *Anim. Product.*, 21(2): 64.
- Menegassi, S.R.O., Pereira, G.R., McManus, C., Roso, V.M., Bremm, C., Koetz, C. Jr., Lopes, J.F. and Barcellos, J.O.J. (2019) Evaluation and prediction of scrotal circumference in beef bulls. *Theriogenology*, 140: 25–32.
- Pagoto, J.M., Benfica, L.F., Borges, M.S., Ligori, V.A., Canesin, R.C., Mercadante, M.E.Z. and Monteiro, F.M. (2023) Relationship between age, scrotal circumference, postweaning weight and semen quality in Nellore and Caracu bulls: A cross-sectional study. *Trop. Anim. Health Prod.*, 55(6): 397.
- Susilawati, T., Sholikah, N., Wahjuningsih, S., Herwiyanti, E. and Yekti, A.P.A. (2020) Relationship of scrotal circumference with spermatozoa production in various breeds of Indonesian local bulls. *Am. J. Anim. Vet. Sci.*, 15(2): 102–107.
- Chenoweth, P.J., Hopkins, F.M., Spitzer, J.C. and Larsen, R.E. (1993) Guidelines for using the bull breeding soundness evaluation form. *Theriogenol. Handb.*, 10: 1–5.
- 13. Coe, P.H. and Gibson, C.D. (1993) Adjusted 200-day scrotal size as a predictor of 365-day scrotal circumference. *Theriogenology*, 40(5): 1065–1072.
- Waite, R.K., Dwyer, C.J., Beggs, D.S., Mansell, P.D., Stevenson, M.A. and Pyman, M.F. (2019) Scrotal circumference, body weight and semen characteristics in growing dairy-breed natural-service bulls in Tasmania, Australia. *N. Z. Vet. J.*, 67(3): 109–116.
- 15. Indriastuti, R., Ulum, M.F., Arifiantini, R.I., Memili, E. and Purwantara, B. (2020) Relationship among body weight, scrotal circumference and sperm quantity of Bali bulls in Baturiti artificial insemination center. *IOP Conf. Ser. Earth Environ. Sci.*, 478: 12004.
- 16. Kastelic, J.P. and Brito, L.F.C. (2012) Ultrasonography

for monitoring reproductive function in the bull. *Reprod. Domest. Anim.*, 47(Suppl 3): 45–51.

- Gnemmi, G. and Lefebvre, R.C. (2009) Ultrasound imaging of the bull reproductive tract: An important field of expertise for veterinarians. *Vet. Clin. Food Anim. Pract.*, 25(3): 767–779.
- Barth, A.D., Alisio, L., Avilés, M., Arteaga, A.A., Campbell, J.R. and Hendrick, S.H. (2008) Fibrotic lesions in the testis of bulls and relationship to semen quality. *Anim. Reprod. Sci.*, 106(3–4): 274–288.
- Brito, L.F.C., Barth, A.D., Wilde, R.E. and Kastelic, J.P. (2012) Testicular ultrasonogram pixel intensity during sexual development and its relationship with semen quality, sperm production, and quantitative testicular histology in beef bulls. *Theriogenology*, 78(1): 69–76.
- Tomlinson, M., Jennings, A., Macrae, A. and Truyers, I. (2017) The value of trans-scrotal ultrasonography at bull breeding soundness evaluation (BBSE): The relationship between testicular parenchymal pixel intensity and semen quality. *Theriogenology*, 89(1): 169–177.
- Foote, R.H. (1969) Research techniques to study reproductive physiology in the male. In: Techniques and Procedures in Animal Science. Anmol Publications Pvt. Ltd., Delhi, p81–110.
- 22. R Core Team. (2019) R: A Language and Environment for Statistical Computing. R Foundation for Statistical Computing, Vienna.
- Chenoweth, P.J., Hopkins, F.M., Spitzer, J.C. and Larsen, R.E. (2010) Guidelines for using the bull breeding soundness evaluation form. *Clin. Theriogenol.*, 2: 43–50.
- 24. Brinks, J.S. (2021) Relationships of scrotal circumference to puberty and subsequent reproductive performance in male and female offspring. In: Factors Affecting Calf Crop, CRC Press, United States, p363–370.

- 25. Perumal, P. (2014) Scrotal circumference and its relationship with testicular growth, age, and body weight in Tho Tho (*Bos indicus*) bulls. *Int. Sch. Res. Notices*, 2014: 249537.
- Brito, L.F.C., Silva, A.E.D., Rodrigues, L.H., Vieira, F.V., Deragon, L.A.G. and Kastelic, J.P. (2002) Effect of age and genetic group on characteristics of the scrotum, testes and testicular vascular cones, and on sperm production and semen quality in AI bulls in Brazil. *Theriogenology*, 58(6): 1175–1186.
- Ahmad, E., Ahmad, N., Naseer, Z., Aleem, M., Khan, M.S., Ashiq, M. and Younis, M. (2011) Relationship of age to body weight, scrotal circumference, testicular ultrasonograms, and semen quality in Sahiwal bulls. *Trop. Anim. Health Prod.*, 43(1): 159–164.
- 28. Ahmad, M. and Asmat, M.T. (2005) Relationship of testicular size and libido to age and season in Sahiwal bulls. *Pak. Vet. J.*, 25: 67–70.
- 29. Koziol, J. and Palmer, C. (2023) Pathophysiology, diagnosis, and management of testicular degeneration in the bull. *Clin. Theriogenol.*, 19:15.
- González-Barrio, D., Diezma-Díaz, C., Gutiérrez-Expósito, D., Tabanera, E., Jiménez-Meléndez, A., Pizarro, M., González-Huecas M, Ferre, I., Ortega-Mora, L.M. and Álvarez-García, G. (2021) Identification of molecular biomarkers associated with disease progression in the testis of bulls infected with *Besnoitia besnoiti*. Vet. Res., 52(1): 106.
- 31. González-Barrio, D., Diezma-Díaz, C., Tabanera, E., Aguado-Criado, E., Pizarro, M., González-Huecas, M, Ferre, I., Jiménez-Meléndez, A., Criado, F., Gutiérrez-Expósito, D., Ortega-Mora, L.M. and Álvarez-García, G. (2020) Vascular wall injury and inflammation are key pathogenic mechanisms responsible for early testicular degeneration during acute besnoitiosis in bulls. *Parasit. Vectors*, 13(1): 113.
